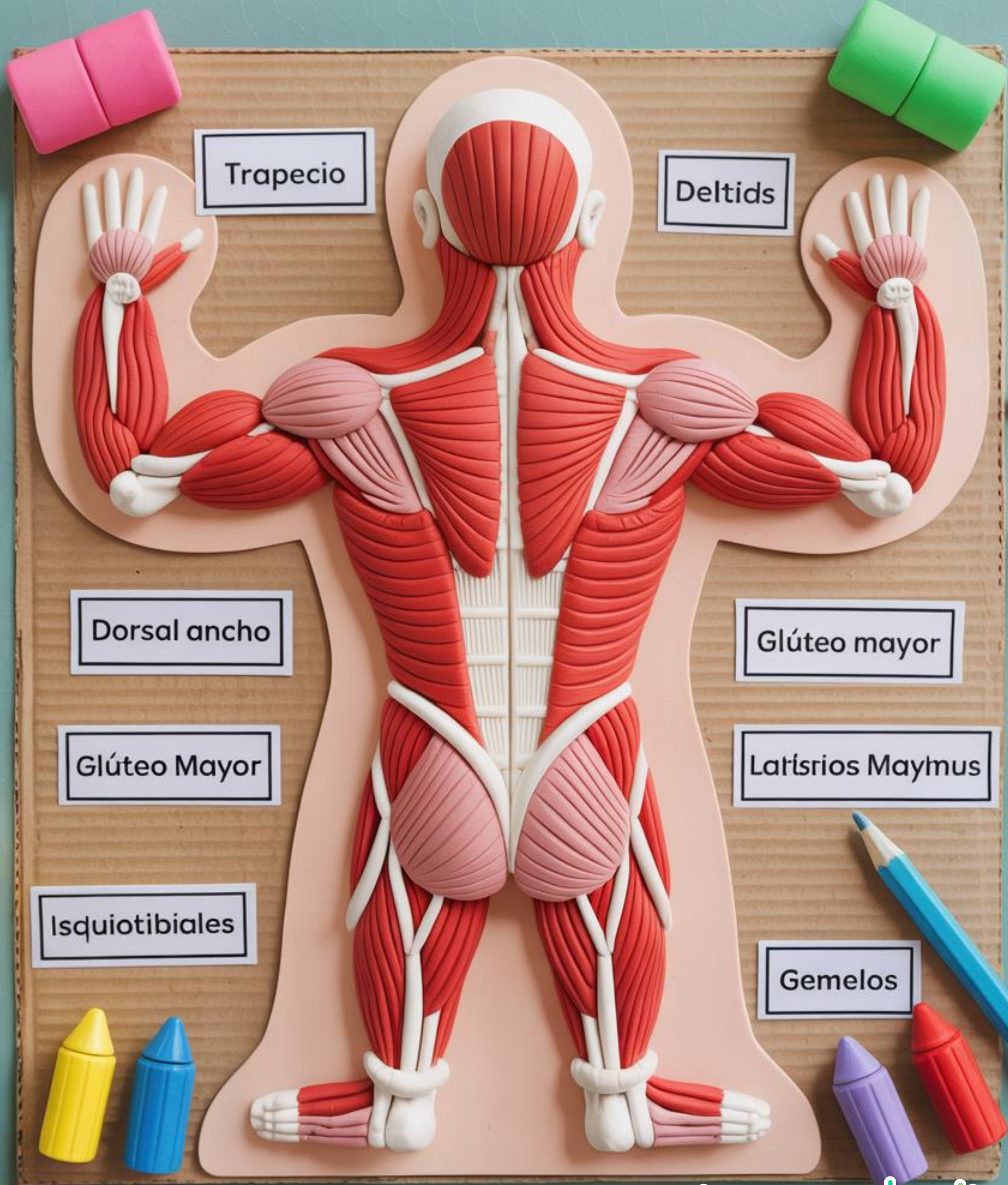




Trapecio

Deltids

Dorsal ancho

Glúteo mayor

Glúteo Mayor

Latísrios Maymus

Isquiotibiales

Gemelos



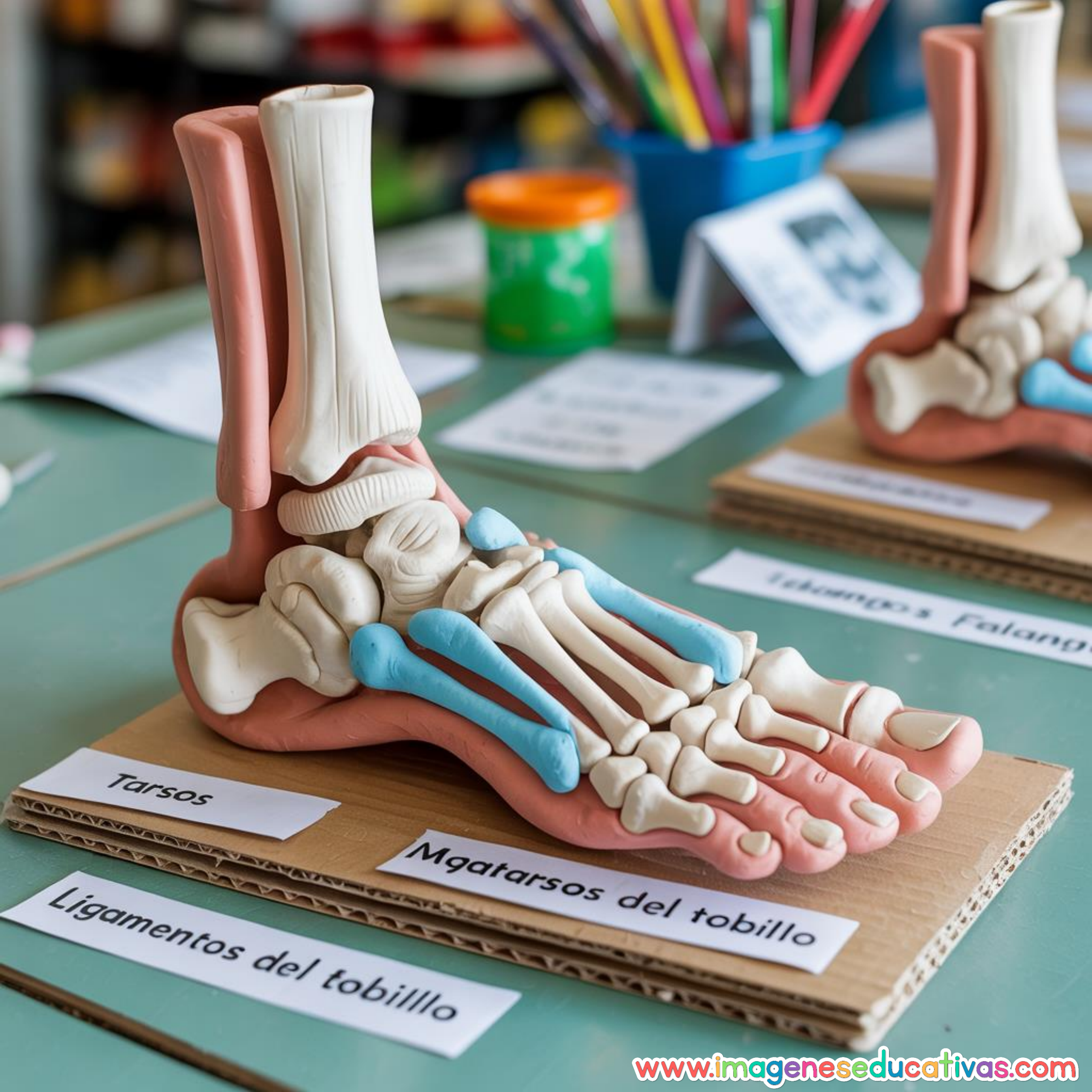

Tarsos

Metatarsos del tobillo

Ligamentos del tobillo

Phalanges



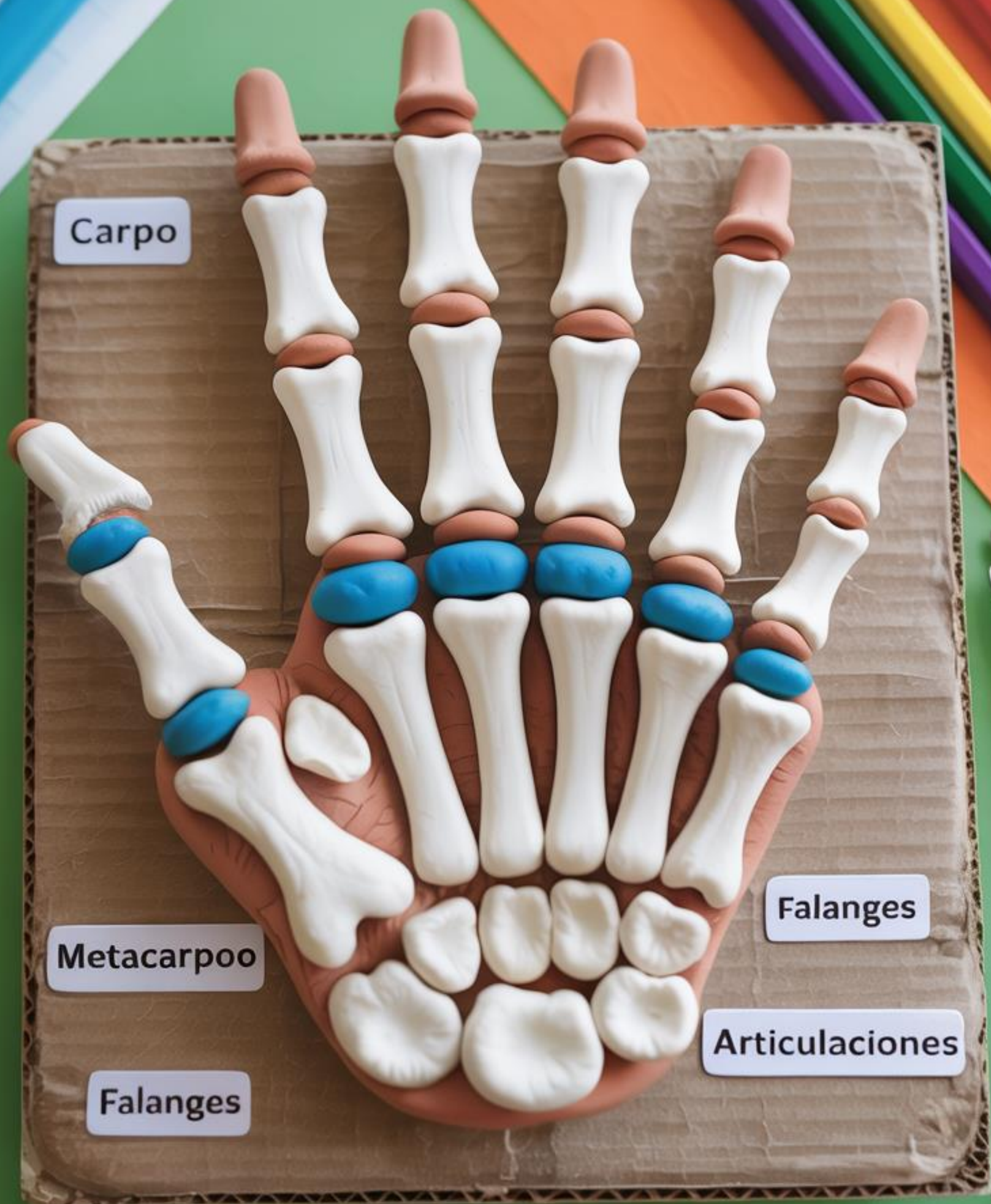

Carpo

Falanges

Metacarpoo

Articulaciones

Falanges



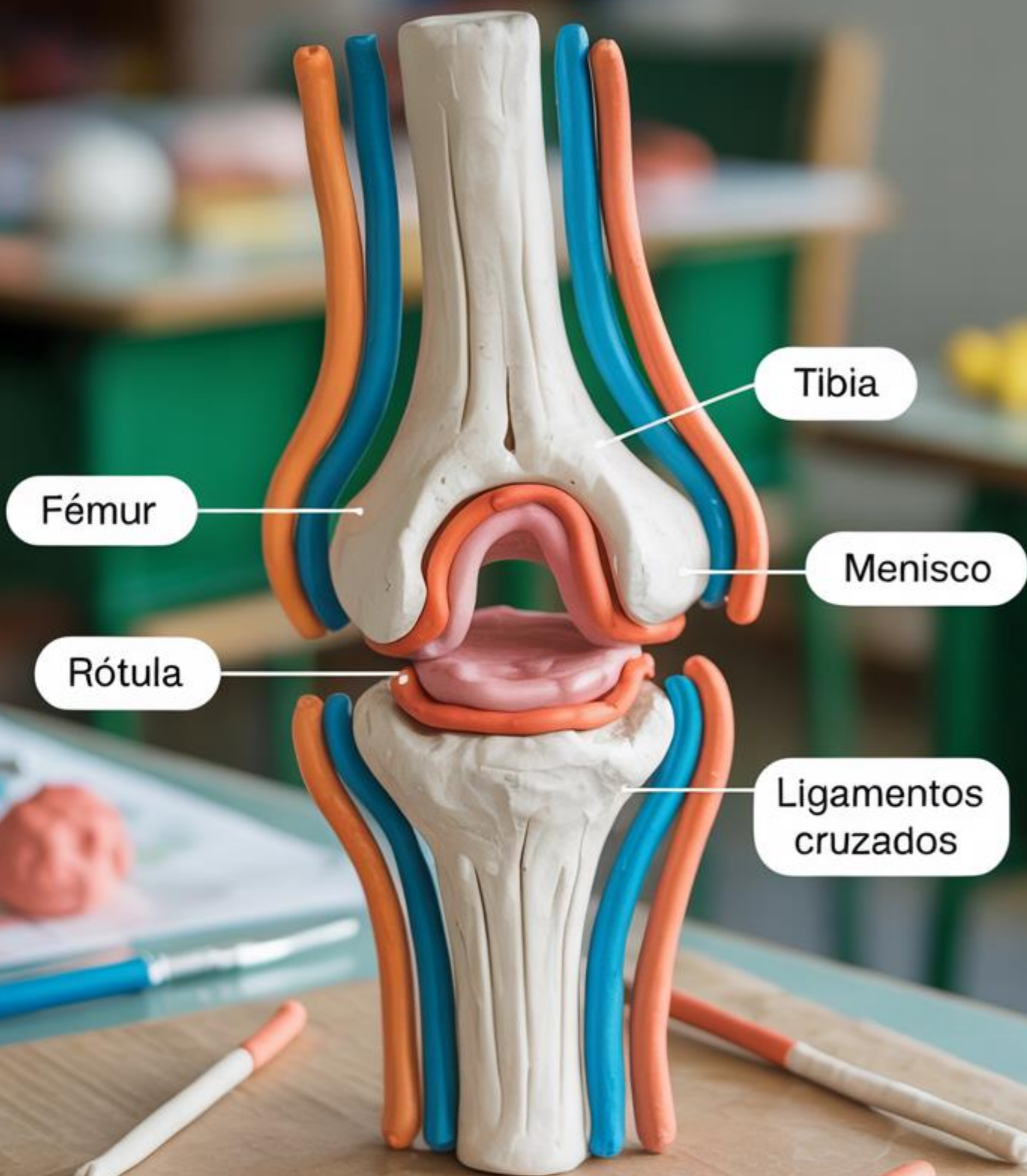

Vértebras  
cervicales

Vértebras  
torácicas

Vértebras  
lumbares

Vértebras  
lumbares

Desclo  
discs

Discos  
interverebrales



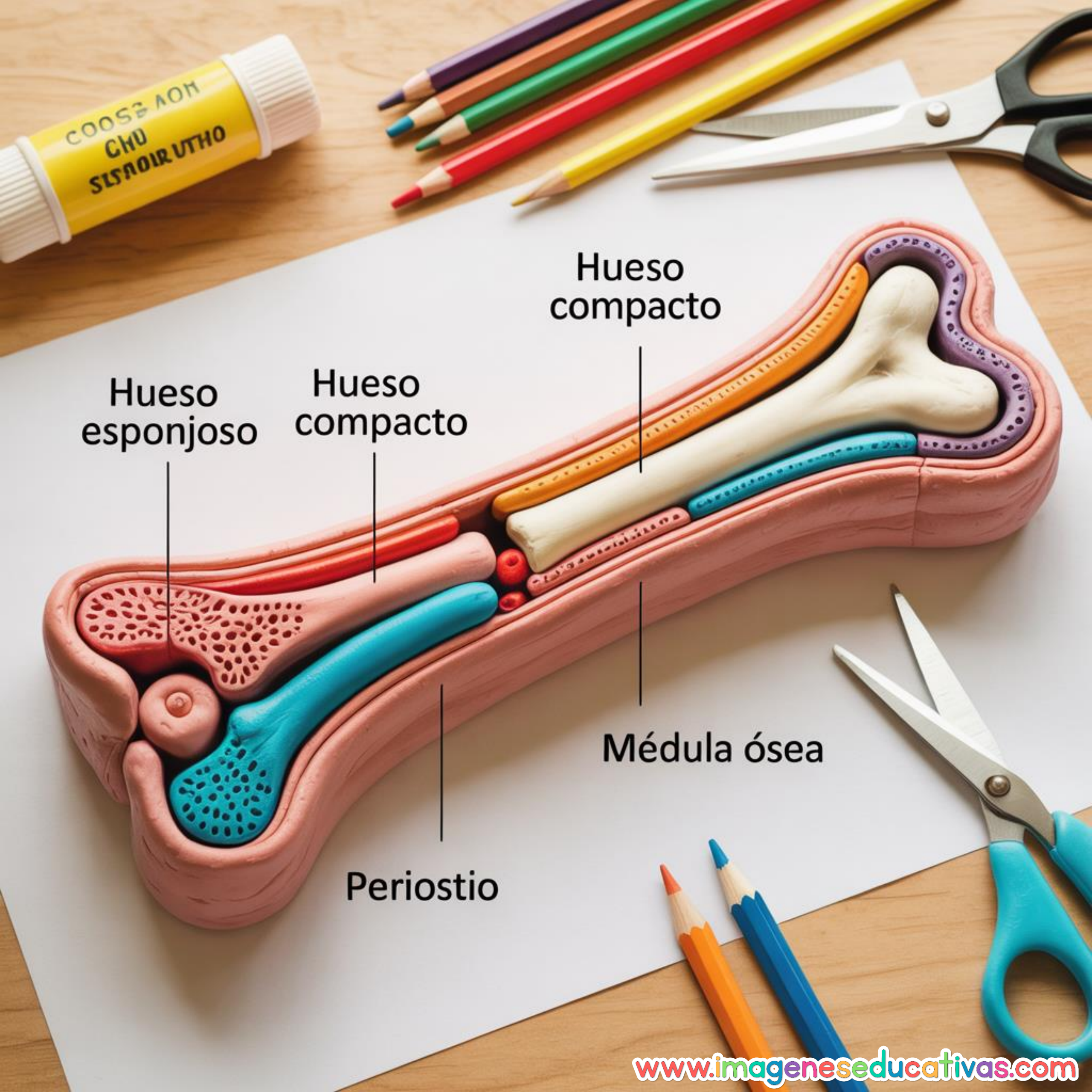

Hueso compacto

Hueso esponjoso

Hueso compacto

Médula ósea

Periostio



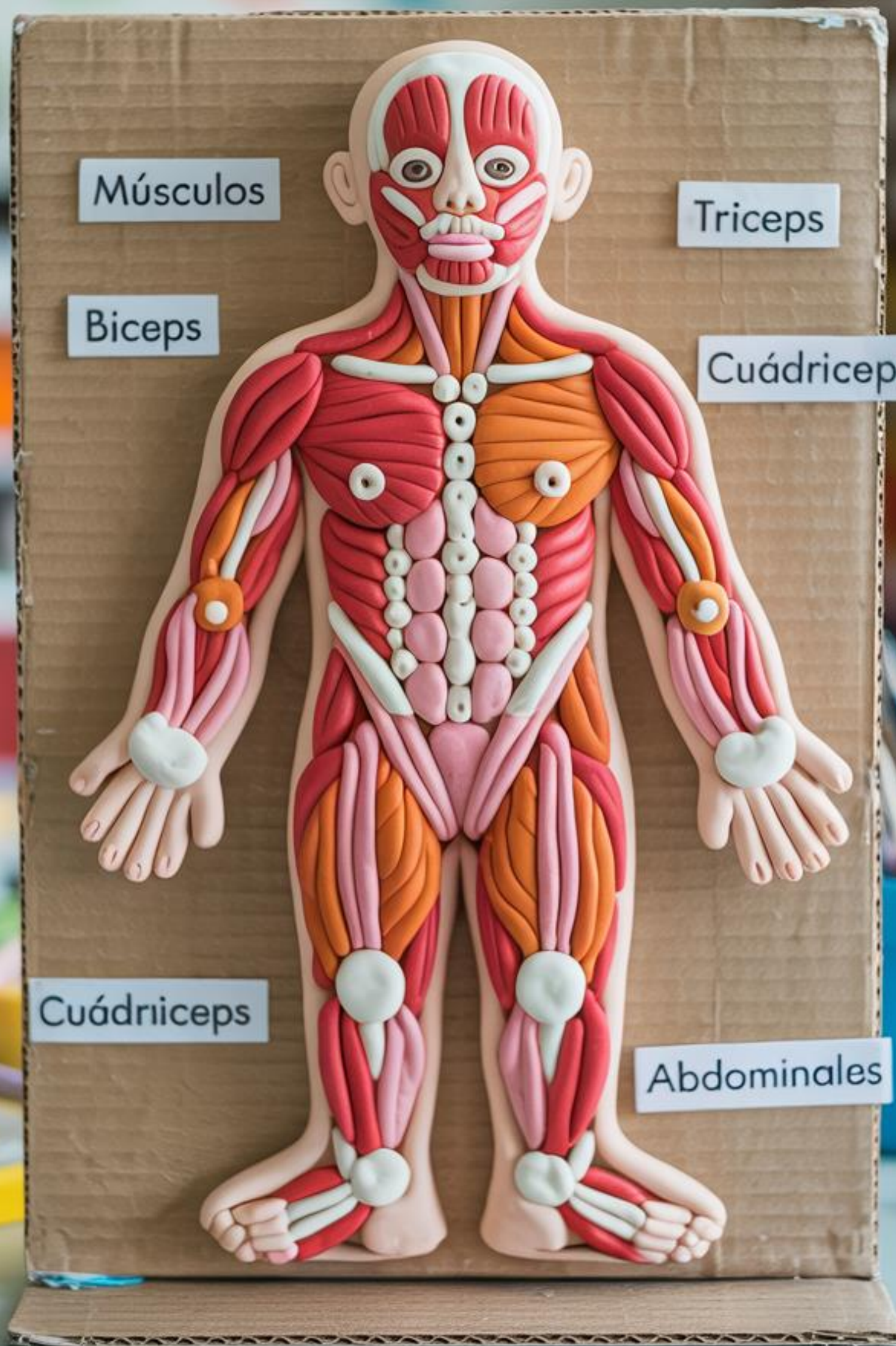

Cartílago

Ligamentos

Articulación  
de la rodilla



Ligamentos

Articulación  
del hombro





